Hyperbaric oxygen may induce angiogenesis in patients suffering from prolonged post-concussion syndrome due to traumatic brain injury

Sigal Tal[b,c,1], Amir Hadanny[a,b,1], Nadav Berkovitz[b,c], Efrat Sasson[d], Eshel Ben-Jacob[e,f,g] and Shai Efrati[a,b,e,f,*]

[a]Sagol Center for Hyperbaric Medicine and Research, Assaf Harofeh Medical Center, Zerifin, Israel
[b]Sackler School of Medicine, Tel-Aviv University, Tel-Aviv, Israel
[c]Radiology Department, Assaf Harofeh Medical Center, Zerifin, Israel
[d]WiseImage, Hod Hasharon, Israel
[e]Research and Development Unit, Assaf HarofehMedical Center, Zerifin, Israel
[f]Sagol School of Neuroscience, Tel-Aviv University, Tel-Aviv, Israel
[g]School of Physics and Astronomy, The Raymond and Beverly Sackler Faculty of Exact Sciences,
Tel-Aviv University, Tel-Aviv, Israel

Abstract.

Purpose: Recent clinical studies present convincing evidence that hyperbaric oxygen therapy (HBOT) may be the coveted neurotherapeutic method for brain repair. One of the most interesting ways in which HBOT can induce neuroplasticity is angiogenesis.

The objective in this study was to assess the neurotherapeutic effect of HBOT in post TBI patients using brain perfusion imaging and clinical cognitive functions.

Methods: Retrospective analysis of patients suffering from chronic neuro-cognitive impairment from TBI treated with HBOT. The HBOT protocol included 60 daily HBOT sessions, 5 days per week. All patients had pre and post HBOT objective computerized cognitive tests (NeuroTrax) and brain perfusion MRI.

Results: Ten post-TBI patients were treated with HBOT with mean of 10.3 ± 3.2 years after their injury. After HBOT, whole-brain perfusion analysis showed significantly increased cerebral blood flow and cerebral blood volume. Clinically, HBOT induced significant improvement in the global cognitive scores ($p = 0.007$). The most prominent improvements were seen in information processing speed, visual spatial processing and motor skills indices.

Conclusion: HBOT may induce cerebral angiogenesis, which improves perfusion to the chronic damage brain tissue even months to years after the injury.

Keywords: Hyperbaric oxygen, angiogenesis, MRI, perfusion, cognitive, TBI, post concussion

1. Introduction

[1]Equal contribution.

*Corresponding author: Dr. Shai Efrati, The Sagol Center for Hyperbaric Medicine and Research, Assaf Harofeh Medical Center, Zerifin 7030, Israel. Tel.: +972 89779395; Fax: +972 89542238; E-mail: efratishai@013.net.

The postconcussion syndrome (PCS) is a common sequelae of traumatic brain injury (TBI), and it is a symptom complex that includes headache, dizziness, neuropsychiatric symptoms, and cognitive impairment

(Bazarian et al., 1999). PCS is most often described in the setting of mild TBI, but it may also occur after moderate and severe TBI. Thirty to 80 percent of patients with mild to moderate brain injury will experience some symptoms of PCS (McCauley et al., 2005). PCS can continue for weeks or months, and up to 25% of all patients experience prolonged PCS (PPCS) in which the symptoms last for over six months (Kashluba et al., 2004).

The most common pathological mechanism in TBI is diffuse shearing of the axonal pathways and small blood vessels, which is also known as diffuse axonal injury (Medana & Esiri, 2003). The secondary pathological mechanisms of TBI include ischemia, mild edema, and other biochemical and inflammatory processes culminating in impaired regenerative and/or healing processes resulting from increasing tissue hypoxia (Kochanek, 2007). Due to the diffuse nature of injury, cognitive impairments are usually the predominant symptoms localized in multiple brain areas (Kushner, 1998; Levin et al., 1987; Sohlberg & Mateer, 2001). The diffuse pathological damage in mild TBI injury cannot be easily visualized by typical neuroimaging methods such as CT or standard MRI and therefore diagnosis relies to a great extent on patients' subjective reports, in addition to cognitive and quality of life tests. However, other neuroimaging modalities such as brain SPECT, PET-CT, perfusion MRI and DTI can reveal structural and functional injury in patients suffering from post-concussion syndrome (Boussi-Gross et al., 2013; Efrati & Ben-Jacob, 2014; Eierud et al., 2014). For example, abnormal blood perfusion can be seen by perfusion MRI (Liu et al., 2013; Niogi et al., 2008).

Recent clinical studies in patients with chronic neurological impairments stemming from stroke, TBI and anoxic brain injury have shown that hyperbaric oxygen therapy (HBOT) may be the coveted neurotherapeutic method for brain repair (Boussi-Gross, et al., 2013; Boussi-Gross et al., 2014; Efrati & Ben-Jacob, 2014, 2014; Hadanny A & S, 2015; Peleg et al., 2013; Wolf et al., 2012). Several mechanisms have been suggested in pre-clinical studies for HBOT-induced neuroplasticity (Chen et al., 2010; Efrati & Ben-Jacob, 2014; Huang & Obenaus, 2011; Lin et al., 2012; Neubauer & James, 1998; Vlodavsky et al., 2006; Zhang et al., 2005). One of the most interesting mechanisms is angiogenesis, which has been tested in animal models (Duan et al., 2014; Lin, et al., 2012; Peng et al., 2014).

In the past few years, new perfusion MRI technique called dynamic susceptibility contrast (DSC) has been developed to measure cerebral blood flow (CBF) and cerebral blood volume (CBV). A direct histological evaluation showed that increased CBF and CBV correlated with brain angiogenesis (Jiang et al., 2005).

The aim of the current study was to evaluate the effects of HBOT on brain perfusion and cognitive functions in patients with chronic neurological deficiencies stemming from mild TBI.

2. Methods

A retrospective analysis of patients suffering from chronic neurocognitive damage due to mild TBI, treated at Sagol Center for Hyperbaric Medicine and Research at the Assaf Harofeh Medical Center, Israel between September 2013 and December 2014. The study was approved by the institutional review board of the hospital.

Inclusion criteria: patients who have completed two MRI brain imaging and were administered two neurocognitive tests, pre- and post- hyperbaric oxygen therapy (HBOT). All patients who agreed to go through the evaluation process signed an informed consent in addition to the informed consent signed for treatment. All patients applied for HBOT on their own interest.

2.1. Hyperbaric oxygen treatment

Patients were treated in a multiplace hyperbaric chamber (HAUX-Life-Support GmbH.) for 50–70 daily hyperbaric sessions, 5 days a week. Each session consisted of 60 minutes of exposure to 100% oxygen at 1.5 ATA. Acceptable compression and decompression rates of 0.8 meter per minute were used. Oxygen was supplied by tight masks.

2.2. MRI scan protocol

All patients underwent MRI scans 1-2 weeks prior to and after HBOT. Imaging was conducted using a 3 Tesla system (Skyra Siemens, Germany). The MRI protocol included the following sequences: T1 pre- and post- gadolinium injection T2, FLAIR, SWI and DSC. The MRI DSC sequence parameters are detailed in the supplementary S-I.

2.3. MRI analysis

MRI analysis was performed by WiseImage (Hod Hasharon, Israel, www.wise-image.com) using in-house software written in Matlab R2011 (Mathworks, Natick, MA). Images were corrected for motion using SPM software (version 8, UCL, London, UK).

DSC analysis was performed as described in previous studies (Ostergaard, Sorensen, et al., 1996; Ostergaard, Weisskoff, et al., 1996). A detailed description can be found in the supplementary material (S-I). In short, 3 types of analysis were performed: histogram analysis of the perfusion values, whole-brain perfusion maps and region of interest values.

2.4. Cognitive assessment

The patients' cognitive functions were assessed by NeuroTrax computerized cognitive tests (NeuroTrax Corp., TX) (Dwolatzky et al., 2003). Tests were administrated 1-2 weeks prior to and after HBOT. NeuroTrax tests evaluate various aspects of brain functions and include Verbal Memory (immediate and delayed recognition), Non-Verbal Memory (immediate and delayed recognition), Go-No-Go Response Inhibition, Problem Solving, Stroop Interference, Finger Tapping, Catch Game, Staged Information Processing Speed (single digit, two-digit and three-digit arithmetic), Verbal Function and Visual Spatial Processing. Cognitive index scores were computed from the normalized outcome parameters for memory, executive function, attention, information processing speed, visual spatial, verbal function and motor skills domains (Achiron et al., 2013; Thaler et al., 2012; Zur et al., 2014). A global cognitive score was computed as the average of all index scores for each individual.

After administration, the NeuroTrax data were uploaded to the NeuroTrax central server, and outcome parameters were automatically calculated using software blind to diagnosis or testing site. To account for the well-known effects of age and education on cognitive performance, each outcome parameter was normalized and fit to an IQ-like scale (mean = 100, S.D. = 15) according to the patient's age and education. The normative data used by NeuroTrax consist of test data from cognitively healthy individuals in controlled research studies at more than 10 sites (Doniger, 2014).

Specifically, the patients were given two different versions of the NeuroTrax test battery before and after HBOT, to allow repeated administrations with minimal learning effects. Test-retest reliability for these versions was evaluated and was found to be high, with no significant learning effect (Schweiger, et al., 2003; Melton, 2005).

2.5. Statistical analysis

In addition to the MRI analysis described above, continuous data were expressed as means ± standard errors. The normal distribution for all variables was tested using the Kolmogorov-Smirnov test. The mean differences between cognitive index scores before and after HBOT were analyzed using two tailed paired *t*-tests or a Wilcoxon signed-rank test. The alpha level was set to 0.05. Data were statistically analyzed using SPSS software (version 22.0).

3. Results

Ten patients suffering from chronic cognitive impairment stemming from TBI who were treated at the Sagol Center for Hyperbaric Medicine and Research between September 2013 and December 2014 fulfilled the inclusion criteria.

Patients' baseline characteristics are summarized in Table 1. The average age was 33.7 ± 3.4 years (13.5–48), and 6 out of the 10 patients (60%) were males. All patients had documented traumatic brain injury 6 months to 27 years (mean 10.3 ± 3.2 years) prior to HBOT. Six (60%) suffered from PCS after moderate to severe TBI and 4 (40%) suffered from PCS after mild TBI.

3.1. Neurocognitive evaluation

The effect of the hyperbaric oxygen treatment on the patients' cognitive functions, as assessed by the eight cognitive summary scores, is summarized in Table 2. HBOT induced a significant improvement in the global cognitive scores with a mean change of 6.8 ± 1.9 ($p = 0.007$). The most striking improvements were seen in the information processing speed (IPS), visual spatial processing (VSP) and motor skill indices, with mean changes of 9.6 ± 2.9 ($p = 0.005$), 10.1 ± 4.2 ($p = 0.0043$) and 9.5 ± 4.5 ($p = 0.013$) respectively. A statistically significant improvement was also found for the memory indices ($p = 0.015$). Executive functions and attention indices improved,

Table 1
Patients' baseline characteristics

Age (years)	33.7 ± 3.4
Sex	
Males	6 (60%)
Females	4 (40%)
Education	
None	1 (10%)
High School	7 (70%)
Academic degree	2 (20%)
Time from trauma (years)	10.3 ± 3.2
Severity of trauma	
Mild	4 (40%)
Moderate	2 (20%)
Severity	4 (40%)
Medications	
SSRI	3 (30%)
Benzodiapezines	1 (10%)
Opiates	1 (10%)
HBO sessions	62 ± 1.0
ATA	
1.5	4 (40%)
2	6 (60%)

Table 2
Cognitive indices at baseline, after Hyperbaric Oxygen Therapy (HBOT)

	Baseline	Post HBOT	Mean change	P-Value
General	84.±3.9	91.2 ± 4.2	6.8 ± 1.9	*0.007
Memory	78.2 ± 7.7	85.3 ± 8.4	7.0 ± 2.3	*0.015
Executive Functions	84.9 ± 3.0	90.2 ± 4.0	5.3 ± 2.9	0.106
Attention	88.6 ± 3.9	93.6 ± 3.3	4.9 ± 2.8	0.113
IPS	78.9 ± 5.2	88.5 ± 5.5	9.6 ± 2.9	*0.005 (W)
VSP	91.5 ± 5.1	101.6 ± 5.0	10.1 ± 4.2	*0.043 (W)
Verbal skills	77.9 ± 10.6	83.4 ± 5.5	5.5 ± 8.0	0.517
Motor skills	89.7 ± 6.4	99.2 ± 3.0	9.5 ± 4.5	*0.013 (W)

Data are expressed as means ± standard errors. IPS = Information processing speed, VSP = Visual spatial processing. W = Wilcoxon signed rank test.

but the pre-post difference did not reach significance (Table 2, Fig. 1).

3.2. Increased brain perfusion

DSC analysis was performed in 10 patients before and after HBOT. The average CBF, CBV and MTT whole brain maps are depicted in Fig. 2, and show the increase in CBF and CBV and the decrease in MTT. In addition, delta maps showed similar increased CBF, CBV and decreased MTT following HBOT.

Whole brain histogram analysis of CBF and CBV was performed and the maximum peak height was
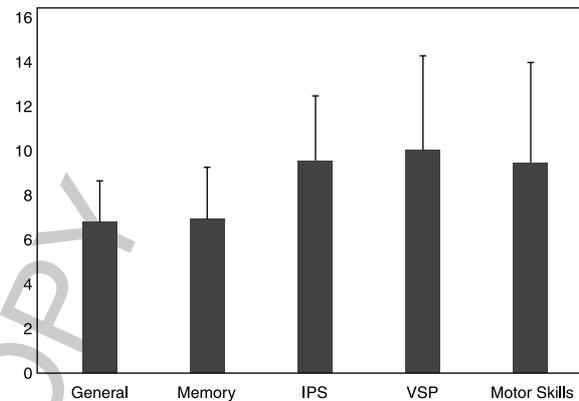

Fig. 1. Improvements in Cognitive function, ADL and quality of life (EQ-5D, EQ-VAS). A. Mean changes of the corresponding cognitive indices at baseline and after HBO2.

calculated before and after HBOT. The patients' average histograms are shown in Fig. 3A (CBF) and Fig. 3B (CBV), which depict an increase in peak height ($p = 0.005$ and $p = 0.002$ respectively).

3.3. Regional changes in blood perfusion and volume

Most of the anatomic structures that presented a significant increase in CBF also exhibited an increase in CBV. Changes were found in grey matter as well as white matter structures (supplementary SI: Table S).

Increases in CBF and CBV were found in regions related to visual functions (cuneus, occipitofrontal fasciculus, lingual gyrus) sensory-motor function (centrum semiovale, cerebellum, postcentral gyrus, precentral gyrus, and striatum) memory and attention (temporal structures, cingulum) as well as the frontal and parietal regions.

4. Discussion

The present study shows for the first time that HBOT induced neuroplasticity can be mediated by enhanced brain angiogenesis in post TBI patients. This was evidenced by increases in CBF and CBV, along with significant cognitive improvement, following HBOT. Furthermore, HBOT may induce angiogenesis even in the late chronic phase ($10.3 ± 3.2$ years after the acute insult).

In standard healthy conditions, the brain utilizes almost all of the oxygen/energy supplied to it. The
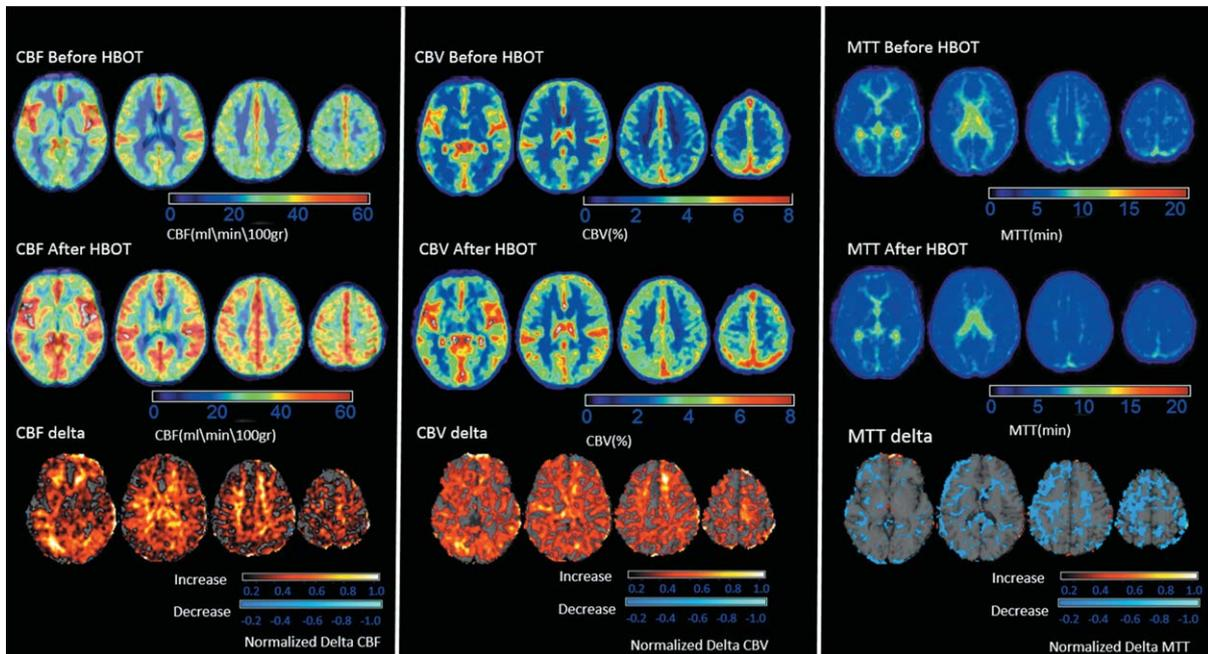
Fig. 2. Average DSC maps pre and post HBOT and DSC normalized delta maps. Top row: CBF, CBV and MTT pre-HBOT. Middle row: CBF, CBV and MTT maps post-HBOT. Bottom row: normalized delta maps, showing increases in CBF and CBV and a decrease in MTT post-HBOT.
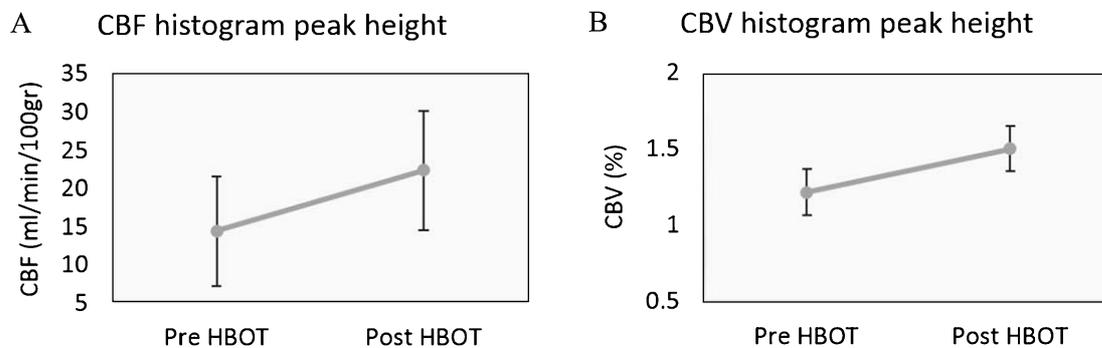

Fig. 3. Global increases in CBF and CBV maps after HBOT. (A) A graph of average histogram peak heights of CBF maps before and after HBOT ($p = 0.005$). (B) A graph of average histogram peak heights of CBV maps before and after HBOT ($p = 0.002$).

global brain hypoperfusion detected in post TBI patients serves as a rate-limiting factor for any regenerative process (Graham & Adams, 1971; Graham et al., 1978; Kim et al., 2010; Ostergaard et al., 2014; Stein et al., 2004). The disproportionate CBF reductions seen in the posterior cingulate cortices, the thalami, and many locations in the frontal cortices suggest widespread but non-uniform hypoperfusion, beyond the hypoperfusion seen in areas of focal cortical injury, which represent the local effects of focal loss of

tissue and its associated perfusion (Kim, et al., 2010). HBOT, by increasing the oxygen level in the blood and body tissues, can supply the energy needed for different brain repair mechanisms (Efrati & Ben-Jacob, 2014). However, in order to maximize the regenerative process of neurons and glia cells, a new, non-hypoxic environment needs to be generated. Various stroke models have strongly suggested that angiogenesis, by delivering the oxygen support, can catalyze brain plasticity, enhance neurogenesis and synaptogenesis and
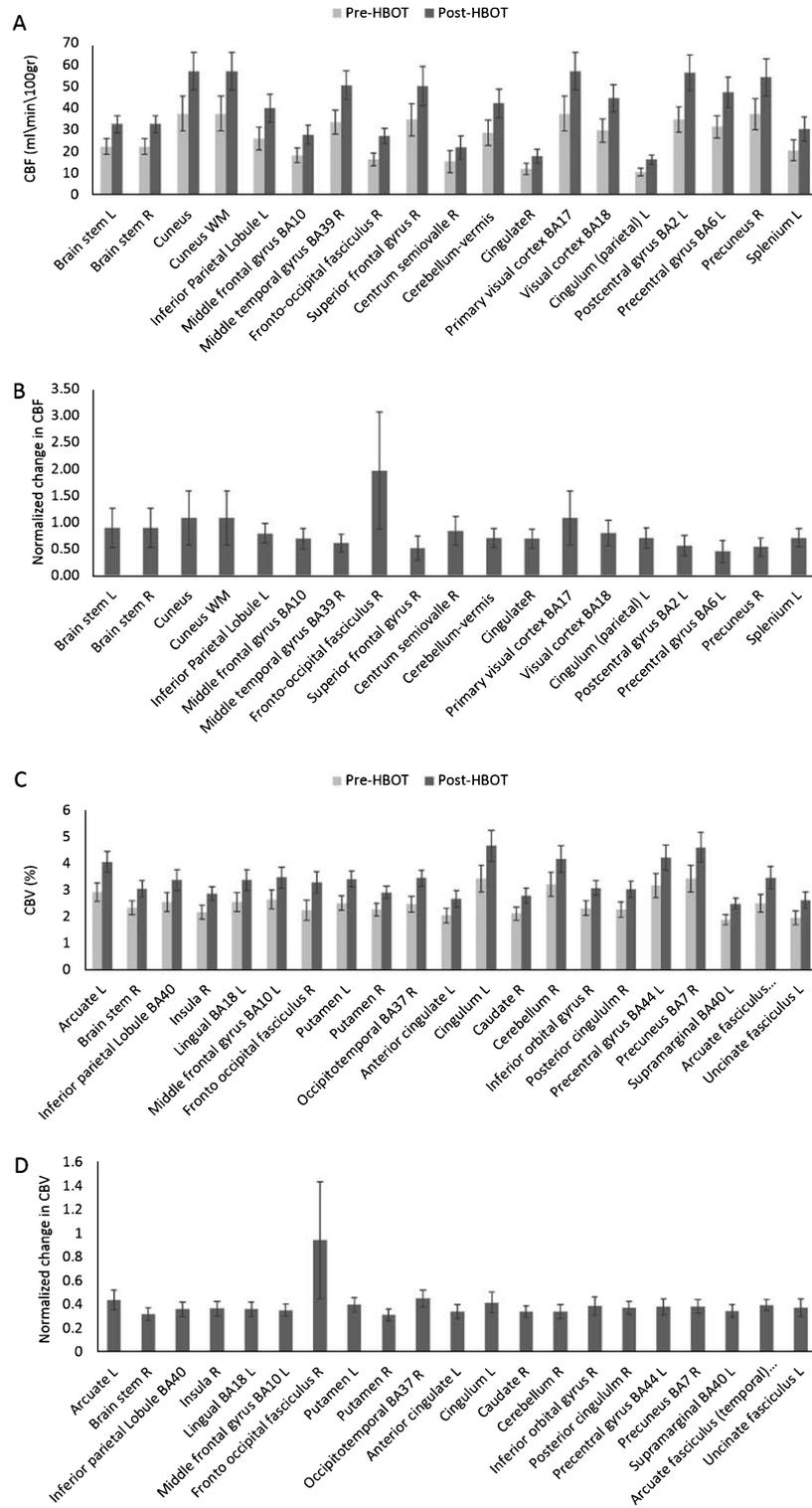
Fig. 4. Graphs of CBF and CBV averages and standard error in significant clusters. (A) Averages of CBF before and after HBOT. (B) Normalized delta of CBF maps. (C) Averages of CBV before and after HBOT. (D) Normalized delta of CBV maps.

foster functional recovery (Chen et al., 2003; Jiang, et al., 2005).

HBOT induced angiogenesis has been amply confirmed in pre-clinical models and can be deduced from brain SPECTs of post stroke and TBI patients even years after the acute insult (Boussi-Gross, et al., 2013; Duan, et al., 2014; Efrati et al., 2013; Lin, et al., 2012; Peng, Yang, & Yang, 2014). In the current study, for the first time in humans, perfusion MRI showed HBOT can induce significant increases CBF and CBV in the injured brain regions (Table 2). The increased perfusion to the malfunctioning tissue, alongside the significant cognitive improvement suggest that impaired tissue perfusion may indeed serve as a rate limiting factor for regeneration and neuroplasticity even years after the acute insult.

Increase in CBF and CBV was found to be correlated with improvement in cognitive functions. Significant increases in cognitive performance were found for visual spatial ability, information processing speed and motor function. Both CBF and CBV increased in the occipital cortex and the occipito-frontal fasciculus which are known to be related to visual processing (Purves, 2012; Urbanski et al., 2008); in parietal regions, including the precuneus and inferior parietal lobule which are known to be related to calculation; (Simon et al., 2002, 2004) and brain regions known to be involved in motor skills such as the Corona Radiata, Striatum, and Cerebellum (Kim & Pope, 2005; Parent & Hazrati, 1995; Timmann et al., 2010). These findings strengthen our conclusion that the neural plasticity, reflected by the cognitive improvement, is induced by the angiogenesis, manifested by the increase in blood flow and volume.

This study, as well as previous studies, was performed on patients with chronic neurocognitive impairment, challenges the hypothetical time limit for possible neuroplasticity after brain injury (Boussi-Gross, et al., 2013, 2014; Efrati & Ben-Jacob, 2014, 2014; Hadanny A & S, 2015; Peleg, et al., 2013; Wolf, et al., 2012). The mean time from the acute insult to initiation of HBOT was 10.3 ± 3.2 years; i.e., when spontaneous improvement is not expected. This demonstrates that appropriate biological trigger can induce neuroplasticity months to years after the acute injury.

Numerous mechanisms of initiation of cellular and vascular repair by HBOT have been suggested in addition to angiogenesis and improved cerebral vascular flow. These include improved mitochondrial function and cellular metabolism, improved BBB and inflammatory reactions, reduced apoptosis, alleviation of oxidative stress, increased levels of neurotrophins and nitric oxide, and up-regulation of axonal guidance agents (Efrati & Ben-Jacob, 2014; Efrati, et al., 2013). Moreover, the effects of HBOT on neurons can be mediated indirectly by glial cells. HBOT may also promote neurogenesis of endogenous neural stem cells (Efrati & Ben-Jacob, 2014; Efrati, et al., 2013). The common denominator underlying all these mechanisms is the fact that they are oxygen-dependent. HBOT may enable the metabolic change simply by supplying the missing energy/oxygen needed for these regeneration processes (Efrati & Ben-Jacob, 2014; Efrati, et al., 2013). The induction of angiogenesis, as demonstrated in this study, may serve as infrastructure that enables the regenerative process and the preservation of newly generated metabolic functioning (Chen, et al., 2003; Jiang, et al., 2005).

Our study has several limitations. The major limitation is the relatively small number of patients, which raises the question regarding the applicability of the findings to larger cohort of post concussion patients. However, the findings seen in perfusion MRI in all the patients are consistent with findings in animal models and provide an important tool for further large scale studies. In addition, the MRI method used in our study– DSC –produced the absolute values of CBF and CBV. These values are expected to be stable between 2 examinations during the chronic stage and no change is expected, within a time period of 3 months, without any significant potent intervention. The cognitive improvement seen here is in line with our earlier randomized controlled trial on mild TBI patients (Boussi-Gross, et al., 2013).

Second, our study lacks an appropriate control group. Nevertheless, one should not expect any "sudden" significant change in absolute CBV, CBF values or significant neurocognitive improvement years after the acute insult.

In addition, previous randomized controlled trial have shown that during 3 months of no intervention, the control group cognitive scores and brain perfusion using SPECT did not change significantly. (Boussi-Gross, et al., 2013).

5. Conclusion

HBOT may induce cerebral angiogenesis in patients suffering from post-concussion syndrome stem-

ming from mild TBI. Angiogenesis which improves perfusion to the areas with chronic injury goes side by side with beneficial effect on cognitive impairments, even months to years after the injury.

Acknowledgments

Special thanks to Efrat Sasson (*Wise-Image*) for her great assistance in the imaging analyses.

References

Achiron, A., Chapman, J., Magalashvili, D., Dolev, M., Lavie, M., Bercovich, E., et al. (2013). Modeling of cognitive impairment by disease duration in multiple sclerosis: A cross-sectional study. *PLoS One*, *8*(8), e71058. doi: 10.1371/journal.pone.0071058

Bazarian, J.J., Wong, T., Harris, M., Leahey, N., Mookerjee, S., & Dombovy, M. (1999). Epidemiology and predictors of post-concussive syndrome after minor head injury in an emergency population. *Brain Inj*, *13*(3), 173-189.

Boussi-Gross, R., Golan, H., Fishlev, G., Bechor, Y., Volkov, O., Bergan, J., et al. (2013). Hyperbaric oxygen therapy can improve post concussion syndrome years after mild traumatic brain injury - randomized prospective trial. *PloS One*, *8*(11), e79995. doi: 10.1371/journal.pone.0079995

Boussi-Gross, R., Golan, H., Volkov, O., Bechor, Y., Hoofien, D., Schnaider Beeri, M., et al. (2014). Improvement of memory impairments in poststroke patients by hyperbaric oxygen therapy. *Neuropsychology*. doi: 10.1037/neu0000149

Chen, J., Zhang, Z.G., Li, Y., Wang, L., Xu, Y.X., Gautam, S.C., et al. (2003). Intravenous administration of human bone marrow stromal cells induces angiogenesis in the ischemic boundary zone after stroke in rats. *Circulation Research*, *92*(6), 692-699. doi: 10.1161/01.RES.0000063425.51108.8D

Chen, Z., Ni, P., Lin, Y., Xiao, H., Chen, J., Qian, G., et al. (2010). Visual pathway lesion and its development during hyperbaric oxygen treatment: A bold- fMRI and DTI study. *Journal of Magnetic Resonance Imaging: JMRI*, *31*(5), 1054-1060. doi: 10.1002/jmri.22142

Doniger, G.M. (2014). Guide to Normative Data. Retrieved July, 16th, 2014, from http://www1.neurotrax.com/docs/norms_guide.pdf

Duan, S., Shao, G., Yu, L., & Ren, C. (2014). Angiogenesis contributes to the neuroprotection induced by hyperbaric oxygen preconditioning against focal cerebral ischemia in rats. *The International Journal of Neuroscience*. doi: 10.3109/00207454.2014.956101

Dwolatzky, T., Whitehead, V., Doniger, G.M., Simon, E.S., Schweiger, A., Jaffe, D., et al. (2003). Validity of a novel computerized cognitive battery for mild cognitive impairment. *BMC Geriatr*, *3*, 4. doi: 10.1186/1471-2318-3-4

Efrati, S., & Ben-Jacob, E. (2014). How and why hyperbaric oxygen therapy can bring new hope for children suffering from cerebral palsy–an editorial perspective. *Undersea Hyperb Med*, *41*(2), 71-76.

Efrati, S., & Ben-Jacob, E. (2014). Reflections on the neurotherapeutic effects of hyperbaric oxygen. *Expert Review of Neurotherapeutics*, *14*(3), 233-236. doi: 10.1586/14737175.2014.884928

Efrati, S., Fishlev, G., Bechor, Y., Volkov, O., Bergan, J., Kliakhandler, K., et al. (2013). Hyperbaric oxygen induces late neuroplasticity in post stroke patients–randomized, prospective trial. *PLoS ONE*, *8*(1), e53716. doi: 10.1371/journal.pone.0053716

Eierud, C., Craddock, R.C., Fletcher, S., Aulakh, M., King-Casas, B., Kuehl, D., et al. (2014). Neuroimaging after mild traumatic brain injury: Review and meta-analysis. *NeuroImage Clinical*, *4*, 283-294. doi: 10.1016/j.nicl.2013.12.009

Graham, D.I., & Adams, J.H. (1971). Ischaemic brain damage in fatal head injuries. *Lancet*, *1*(7693), 265-266.

Graham, D.I., Adams, J.H., & Doyle, D. (1978). Ischaemic brain damage in fatal non-missile head injuries. *J Neurol Sci*, *39*(2-3), 213-234.

Hadanny A, G. H., Fishlev, G., Bechor, Y., Volkov, O., Suzin, G., Ben-Jacob, E., & S, E. (2015). Hyperbaric oxygen can induce neuroplasticity and improve cognitive function of patients suffering from anoxic brain damage. *Restorative Neurology and Neurosciences*, (Accepted).

Huang, L., & Obenaus, A. (2011). Hyperbaric oxygen therapy for traumatic brain injury. *Medical Gas Research 1*(1), 21. doi: 10.1186/2045-9912-1-21

Jiang, Q., Zhang, Z.G., Ding, G.L., Zhang, L., Ewing, J.R., Wang, L., et al. (2005). Investigation of neural progenitor cell induced angiogenesis after embolic stroke in rat using MRI. *Neuroimage*, *28*(3), 698-707. doi: 10.1016/j.neuroimage.2005.06.063

Kashluba, S., Paniak, C., Blake, T., Reynolds, S., Toller-Lobe, G., & Nagy, J. (2004). A longitudinal, controlled study of patient complaints following treated mild traumatic brain injury. *Arch Clin Neuropsychol*, *19*(6), 805-816. doi: 10.1016/j.acn.2003.09.005

Kim, J., Whyte, J., Patel, S., Avants, B., Europa, E., Wang, J., et al. (2010). Resting cerebral blood flow alterations in chronic traumatic brain injury: An arterial spin labeling perfusion FMRI study. *J Neurotrauma*, *27*(8), 1399-1411. doi: 10.1089/neu.2009.1215

Kim, J.S., & Pope, A. (2005). Somatotopically located motor fibers in corona radiata: Evidence from subcortical small infarcts. *Neurology*, *64*(8), 1438-1440. doi: 10.1212/01.WNL.0000158656.09335.E7

Kochanek, P.M., Clark, R.S.B., & Jenkins, L.W. (2007). TBI: Pathobiology. In: Zasler, N.D., Katz, D.I., Zafonte, R.D. (Ed.), *Brain injury medicine*, Demos medical publishing, NY, pp. 81-92.

Kushner, D. (1998). Mild traumatic brain injury: Toward understanding manifestations and treatment. *Archives of Internal Medicine*, *158*(15), 1617-1624.

Levin, H.S., Mattis, S., Ruff, R.M., Eisenberg, H.M., Marshall, L.F., Tabaddor, K., et al. (1987). Neurobehavioral outcome following minor head injury: A three-center study. *Journal of Neurosurgery*, *66*(2), 234-243. doi: 10.3171/jns.1987.66.2.0234

Lin, K.C., Niu, K.C., Tsai, K.J., Kuo, J.R., Wang, L.C., Chio, C.C., et al. (2012). Attenuating inflammation but stimulating both angiogenesis and neurogenesis using hyperbaric oxygen in rats with traumatic brain injury. *The Journal*

of Trauma and Acute Care Surgery, *72*(3), 650-659. doi: 10.1097/TA.0b013e31823c575f

Liu, W., Wang, B., Wolfowitz, R., Yeh, P.H., Nathan, D.E., Graner, J., et al. (2013). Perfusion deficits in patients with mild traumatic brain injury characterized by dynamic susceptibility contrast MRI. *NMR Biomed*, *26*(6), 651-663. doi: 10.1002/nbm.2910

McCauley, S.R., Boake, C., Pedroza, C., Brown, S.A., Levin, H.S., Goodman, H.S., et al. (2005). Postconcussional disorder: Are the DSM-IV criteria an improvement over the ICD-10? *The Journal of Nervous and Mental Disease*, *193*(8), 540-550.

Medana, I.M., & Esiri, M.M. (2003). Axonal damage: A key predictor of outcome in human CNS diseases. *Brain: A Journal of Neurology*, *126*(Pt 3), 515-530.

Melton, J.L. (2005). Psychometric evaluation of the Mindstreams neuropsychological screening tool (pp. 06-10). Panama City (FL): Navy Experimental Diving Unit (US).

Neubauer, R.A., & James, P. (1998). Cerebral oxygenation and the recoverable brain. *Neurological Research*, *20*(Suppl 1), S33-S36.

Niogi, S.N., Mukherjee, P., Ghajar, J., Johnson, C., Kolster, R.A., Sarkar, R., et al. (2008). Extent of microstructural white matter injury in postconcussive syndrome correlates with impaired cognitive reaction time: A 3T diffusion tensor imaging study of mild traumatic brain injury. *AJNR Am J Neuroradiol*, *29*(5), 967-973. doi: 10.3174/ajnr. A0970

Ostergaard, L., Engedal, T.S., Aamand, R., Mikkelsen, R., Iversen, N.K., Anzabi, M., et al. (2014). Capillary transit time heterogeneity and flow-metabolism coupling after traumatic brain injury. *J Cereb Blood Flow Metab*, *34*(10), 1585-1598. doi: 10.1038/jcbfm.2014.131

Ostergaard, L., Sorensen, A.G., Kwong, K.K., Weisskoff, R.M., Gyldensted, C., & Rosen, B.R. (1996). High resolution measurement of cerebral blood flow using intravascular tracer bolus passages. Part II: Experimental comparison and preliminary results. *Magn Reson Med*, *36*(5), 726-736.

Ostergaard, L., Weisskoff, R.M., Chesler, D.A., Gyldensted, C., & Rosen, B.R. (1996). High resolution measurement of cerebral blood flow using intravascular tracer bolus passages. Part I: Mathematical approach and statistical analysis. *Magn Reson Med*, *36*(5), 715-725.

Parent, A., & Hazrati, L.N. (1995). Functional anatomy of the basal ganglia. I. The cortico-basal ganglia-thalamo-cortical loop. *Brain Res Brain Res Rev*, *20*(1), 91-127.

Peleg, R.K., Fishlev, G., Bechor, Y., Bergan, J., Friedman, M., Koren, S., et al. (2013). Effects of hyperbaric oxygen on blood glucose levels in patients with diabetes mellitus, stroke or traumatic brain injury and healthy volunteers: A prospective, crossover, controlled trial. *Diving and Hyperbaric Medicine*, *43*(4), 218-221.

Peng, Z.R., Yang, A.L., & Yang, Q.D. (2014). The effect of hyperbaric oxygen on intracephalic angiogenesis in rats with intracerebral hemorrhage. *Journal of the Neurological Sciences*, *342*(1-2), 114-123. doi: 10.1016/j.jns.2014.04.037

Purves, D. (2012). *Neuroscience* (5th ed.), Sinauer Associates, Sunderland, MA.

Schweiger, A., G.M.D., Dwolatzky, T., Jaffe, D., & Simon, E.S. (2003). Reliability of a novel computerized neuropsychological battery for mild cognitive impairment. *Acta Neuropsychologica*, *1*(4), 407-413.

Simon, O., Kherif, F., Flandin, G., Poline, J.B., Rivière, D., Mangin, J.F., et al. (2004). Automatized clustering and functional geometry of human parietofrontal networks for language, space, and number. *Neuroimage*, *23*(3), 1192-1202. doi: 10.1016/j.neuroimage.2004.09.023

Simon, O., Mangin, J.F., Cohen, L., Le Bihan, D., & Dehaene, S. (2002). Topographical layout of hand, eye, calculation, and language-related areas in the human parietal lobe. *Neuron*, *33*(3), 475-487.

Sohlberg, M.M., & Mateer, C.A. (2001). Cognitive Rehabilitation: An Integrative Neuropsychological Approach. NY: The Guilford Press.

Stein, S.C., Graham, D.I., Chen, X.H., & Smith, D.H. (2004). Association between intravascular microthrombosis and cerebral ischemia in traumatic brain injury. *Neurosurgery*, *54*(3), 687-691. discussion 691.

Thaler, A., Mirelman, A., Gurevich, T., Simon, E., Orr-Urtreger, A., Marder, K., et al. (2012). Lower cognitive performance in healthy G2019S LRRK2 mutation carriers. *Neurology*, *79*(10), 1027-1032. doi: 10.1212/WNL.0b013e3182684646

Timmann, D., Drepper, J., Frings, M., Maschke, M., Richter, S., Gerwig, M., et al. (2010). The human cerebellum contributes to motor, emotional and cognitive associative learning. A review. *Cortex*, *46*(7), 845-857. doi: 10.1016/j.cortex.2009.06.009

Urbanski, M., Thiebaut de Schotten, M., Rodrigo, S., Catani, M., Oppenheim, C., Touzé, E., et al. (2008). Brain networks of spatial awareness: Evidence from diffusion tensor imaging tractography. *J Neurol Neurosurg Psychiatry*, *79*(5), 598-601. doi: 10.1136/jnnp.2007.126276

Vlodavsky, E., Palzur, E., & Soustiel, J.F. (2006). Hyperbaric oxygen therapy reduces neuroinflammation and expression of matrix metalloproteinase-9 in the rat model of traumatic brain injury. *Neuropathology and Applied Neurobiology*, *32*(1), 40-50. doi: 10.1111/j.1365-2990.2005.00698.x

Wolf, E.G., Prye, J., Michaelson, R., Brower, G., Profenna, L., & Boneta, O. (2012). Hyperbaric side effects in a traumatic brain injury randomized clinical trial. *Undersea & Hyperbaric Medicine: Journal of the Undersea and Hyperbaric Medical Society, Inc*, *39*(6), 1075-1082.

Zhang, J.H., Lo, T., Mychaskiw, G., & Colohan, A. (2005). Mechanisms of hyperbaric oxygen and neuroprotection in stroke. *Pathophysiology: The Official Journal of the International Society for Pathophysiology / ISP*, *12*(1), 63-77. doi: 10.1016/j.pathophys.2005.01.003

Zur, D., Naftaliev, E., & Kesler, A. (2014). Evidence of multidomain mild cognitive impairment in idiopathic intracranial hypertension. *J Neuroophthalmol*. doi: 10.1097/WNO.0000000000000199